

Intussuscepting tumours.

Two axial CT images. The upper one shows a jejunal adenocarcinoma.

The lower one shows a midgut neuro-endocrine tumour.

In both cases they were acting as the point of an intussusception.

Adenocarcinoma of jejunum.



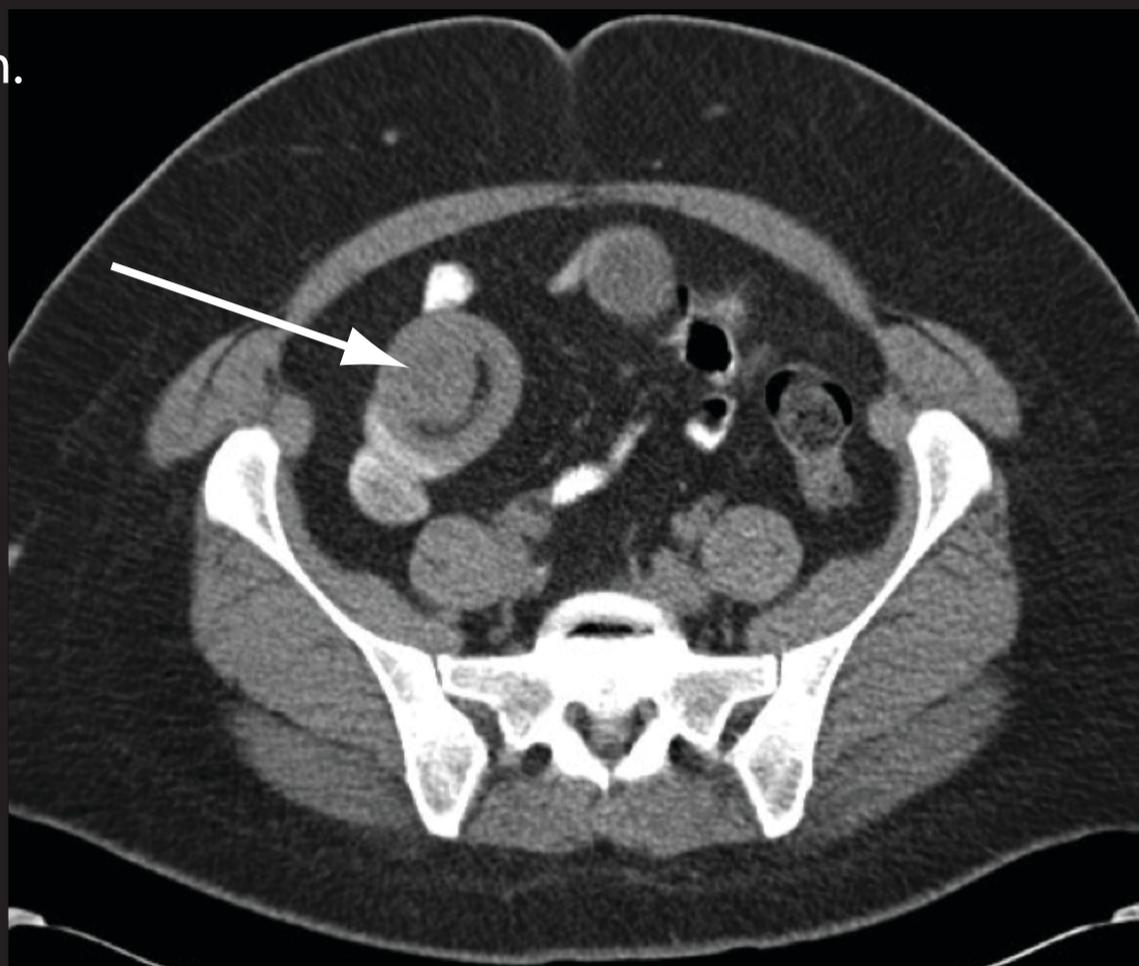

Neuroendocrine tumour of midgut

